EM EKG Fundamentals

68yM with PMHx of DM2, HTN brought to urgent care after syncopal episode at home. EKG completed and transferred to the ED. Patient mumbles/withdraws to noxious stimuli.

HR: 140 BP: 70/40

RR: 22

What is your interpretation of the EKG from the Urgent Care?

History/Clinical Picture U Waves

Rate T Waves

Rhythm PR Interval

Axis QRS Width

P Waves ST Segment

Q/R/S Waves QT Interval

What is your interpretation of the ED EKG?

History/Clinical Picture U Waves

Rate T Waves

Rhythm PR Interval

Axis QRS Width

P Waves ST Segment

Q/R/S Waves QT Interval

What is the algorithm for management of wide complex tachycardia?

Resource Links: <u>Life in the Fast Lane</u> <u>Life in the Fast Lane</u> <u>Dr. Steve Smith's Blog</u>

Urgent Care ECG

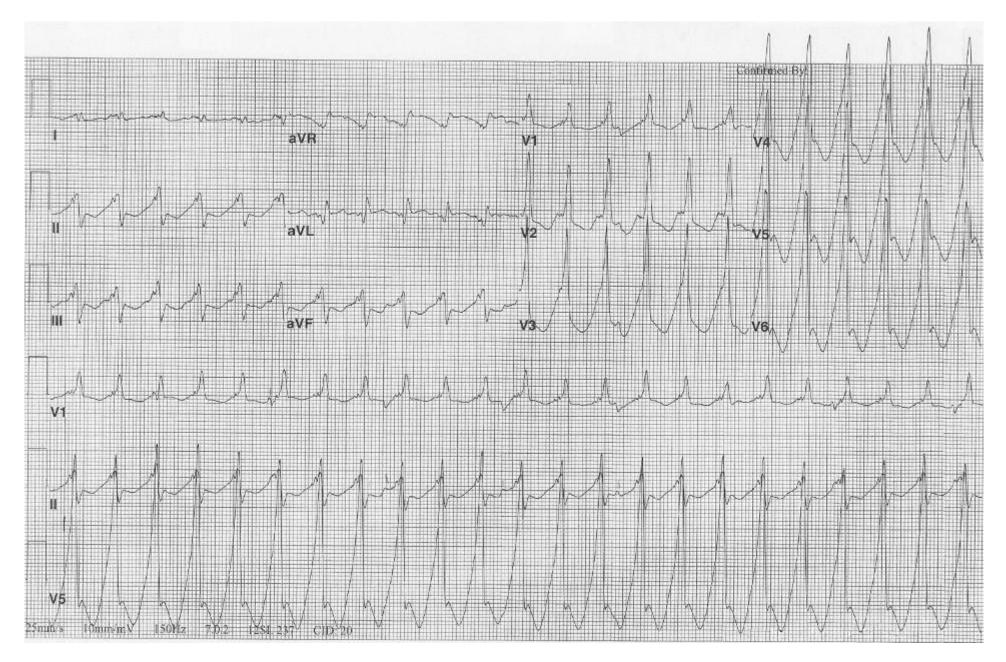

ED ECG

