Foundations EKG II - Unit 7, Case 27



54yoF presents for syncope. She is currently asymptomatic

QT Interval

HR: 55 BP: 146/99

RR: 12 O2 Sat: 99%

What is your interpretation of the EKG?	
History/Clinical Picture	
Rate	What part of the conduction system Is affected in this EKG?
Rhythm	
Axis	
	What is the clinical significance of this EKG finding?
P Waves	
Q/R/S Waves	
T Waves	
U Waves	
PR Interval	
QRS Width	
ST Segment	

Triage EKG—Unit 7, Case 27



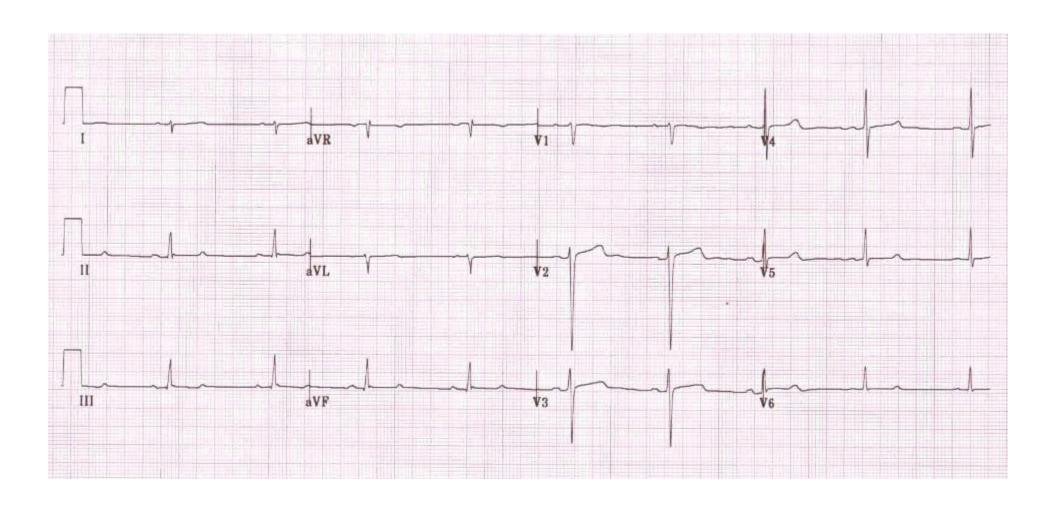

Courtesy of Edward Burns of <u>Life in the Fast Lane</u>

Creative Commons License