## Foundations EKG II - Unit 8, Case 29

HR: 90

RR: 12

BP: 90/50

O2 Sat: 99%

51 y/o F with PMH of SLE presents via EMS following a PEA arrest while running a marathon. She was intubated in the field and received three rounds of CPR and epinephrine before ROSC.

What is your interpretation of the EKG?	
History/Clinical Picture	
Rate	
Rhythm	What is your differential diagnosis for these EKG findings
Axis	
P Waves	How would you manage this patient in the ED?
Q/R/S Waves	
T Waves	
U Waves	
PR Interval	
QRS Width	
ST Segment	
QT Interval	

## What is your interpretation of the FKG?



Triage EKG—Unit 8, Case 29

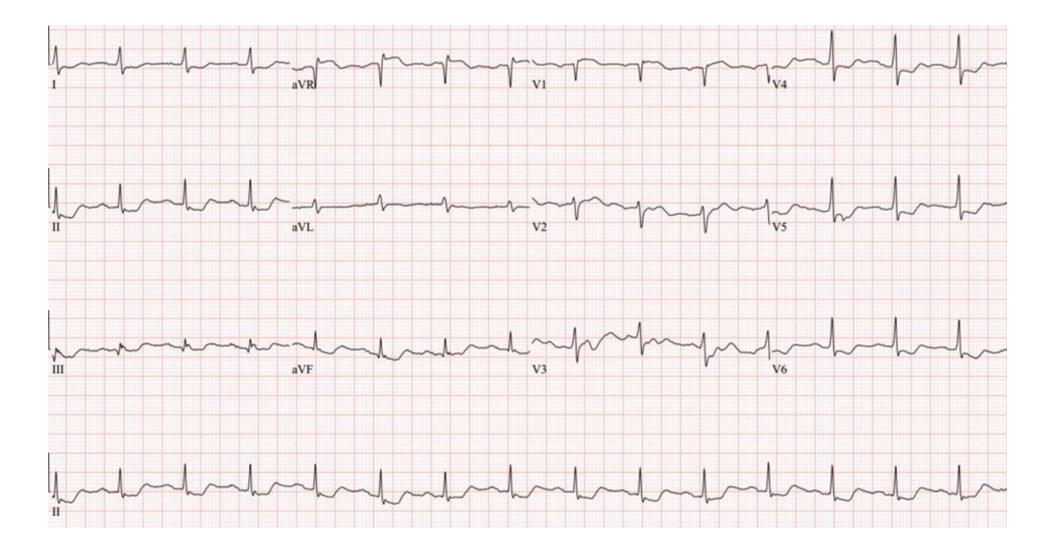

EKG courtesy of Shanna Jones, MD

