Foundations EKG II - Unit 8, Case 32



77 y/o M with PMH of HTN, DM presents for chest pressure radiating to both arms, and dyspnea, that occurred while raking leaves.

HR: 90 BP: 100/60 RR: 18 O2 Sat: 98%

ST Segment

QT Interval

What is your interpretation of the EKG?	
History/Clinical Picture	
Rate	What is your first step in the management of this patient?
Rhythm	
Axis	
P Waves	What medication is contraindicated in this situation?
Q/R/S Waves	
T Waves	
U Waves	If the patient developed worsening hypotension, what
	would be your first step?
PR Interval	
QRS Width	

Triage EKG—Unit 8, Case 32



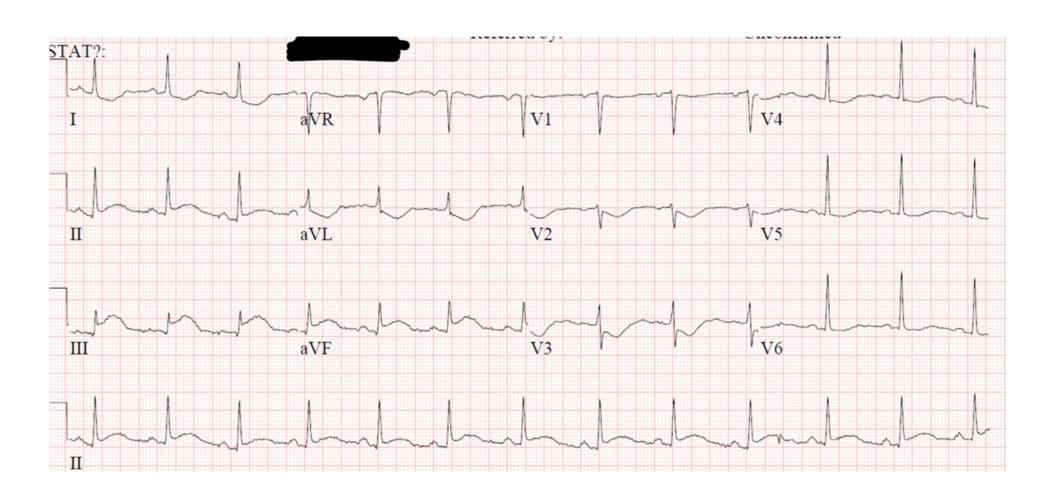

Repeat EKG—Unit 8, Case 32



