## Foundations EKG II - Unit 10, Case 38

63 y/o M with PMH of HTN, HL, and BPH presents for nausea, suprapubic discomfort, and inability to urinate for 2 days.

HR: 76	BP: 150/90
RR: 14	O2 Sat: 96%



## What is your interpretation of the EKG?

History/Clinical Picture	
Rate	Putting the EKG together with the clinical history, what do you think is going on with this patient?
Rhythm	
Axis	
P Waves	How would you manage this patient in the ED?
Q/R/S Waves	
T Waves	
U Waves	
PR Interval	
QRS Width	
ST Segment	
QT Interval	

Triage EKG—Unit 10, Case 38

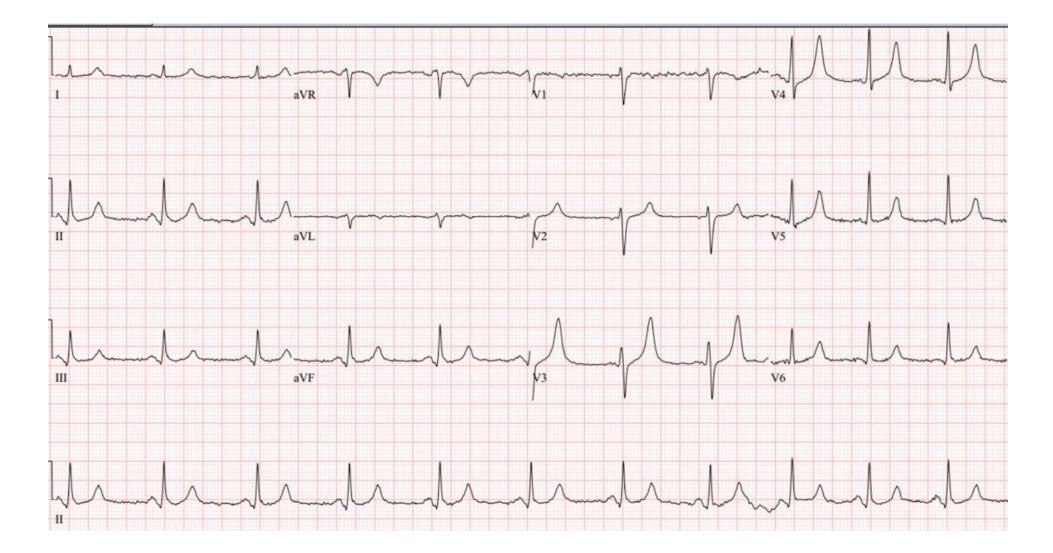

EKG courtesy of Shanna Jones, MD

