Foundations EKG II - Unit 11, Case 42

21 y/o M with no PMH presents for syncope without a prodrome that occurred while riding his bike. He reports an episode of palpitations and pre-syncope 3 weeks ago.

HR: 70	BP: 120/70
RR: 12	O2 Sat: 98%



What is your interpretation of the EKG?

History/Clinical Picture	
Rate	What is your diagnosis?
Rhythm	
Axis	
	How would you disposition this patient? Does this
P Waves	episode of syncope merit inpatient admission, or is it safe to discharge him home?
Q/R/S Waves	
T Waves	
U Waves	
PR Interval	
QRS Width	
ST Segment	
QT Interval	

Triage EKG—Unit 11, Case 42

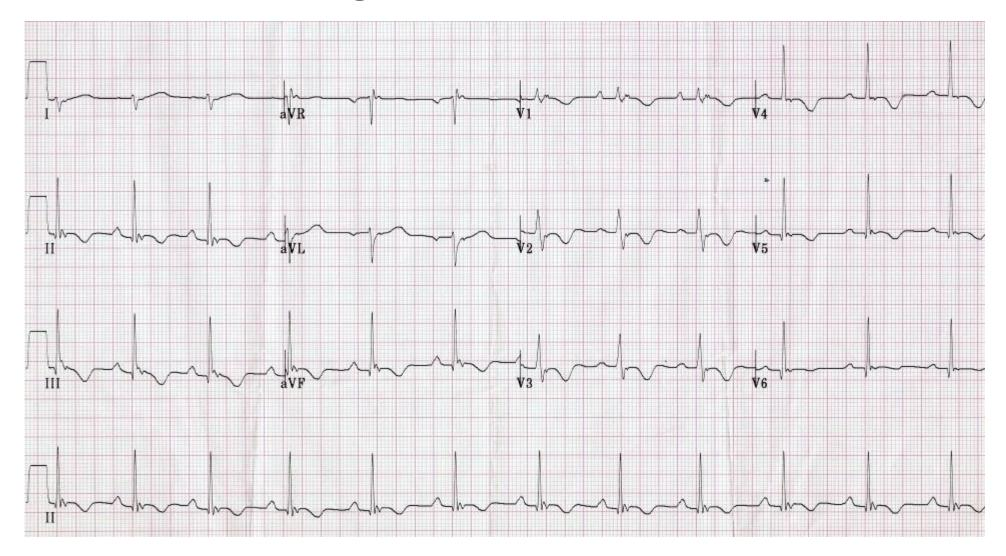

Courtesy of Edward Burns of Life in the Fast Lane

Creative Commons License