

Foundations EKG I - Unit 2, Case 6



65 y/o M with a history of a STEMI 3 weeks ago presents to the ED from his cardiologists office because an outpatient echo this morning showed a “clot in my heart”. He has had not chest pain since his MI 3 weeks ago.

HR: 65 BP: 118/66

RR: 12 O2 Sat: 98%

What is your interpretation of the EKG?

History/Clinical Picture

Rate

Rhythm

Axis

P Waves

Q/R/S Waves

T Waves

U Waves

PR Interval

QRS Width

ST Segment

QT Interval

Putting the EKG together with the clinical history, what do you think is going on with this patient?

How should this patient be managed?

Triage EKG—Unit 2, Case 6



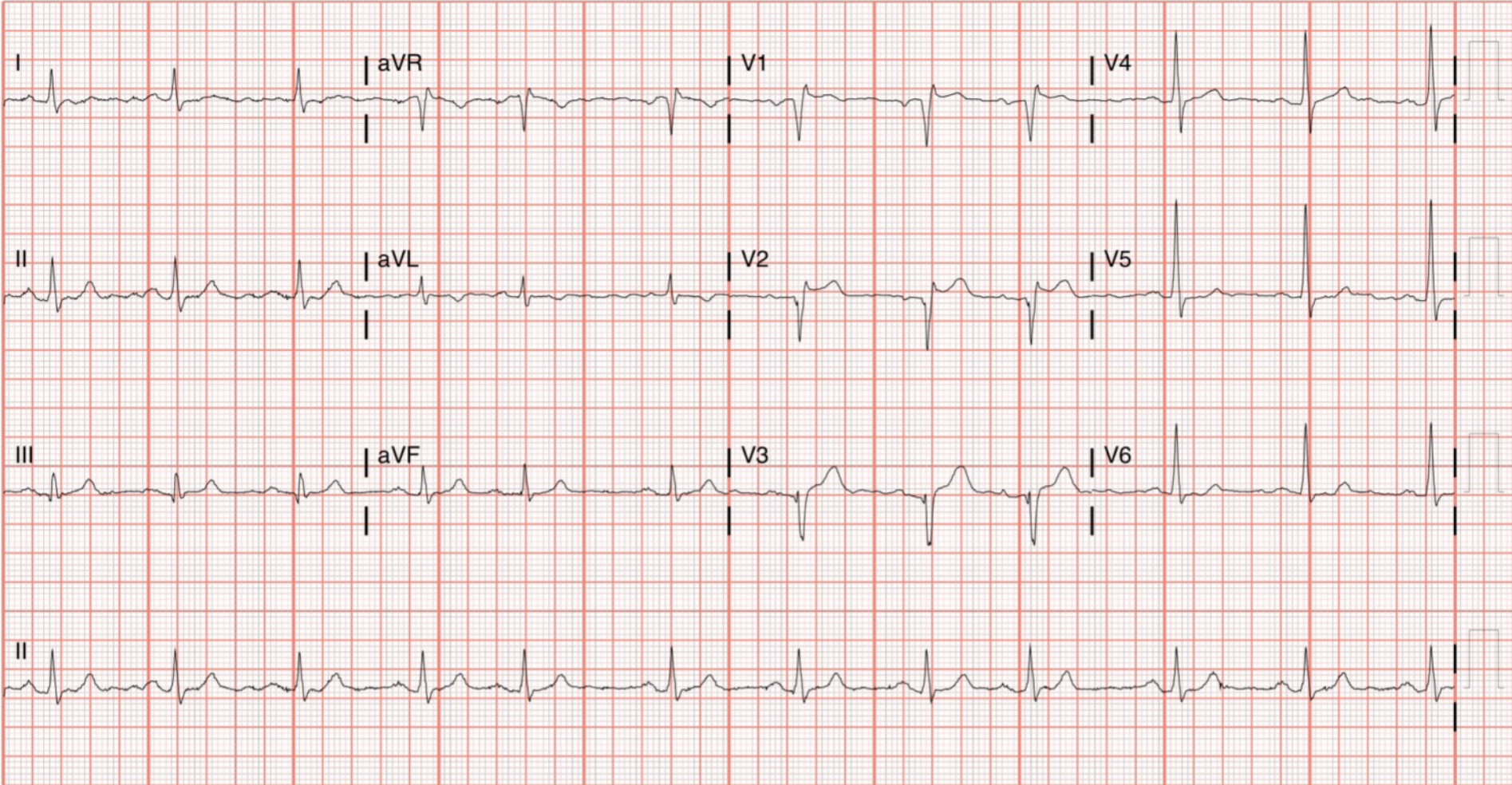

EKG courtesy of Robert Cooney, MD, MS